



HOLY C.O.W.!

IT'S...

Clinical Question of the Week #1
June 30th, 2008 through July 7th, 2008

Please e-mail your answers to Kuo, Tim, Wendy, or Kevin (klian@mednet.ucla.edu; tprovias@mednet.ucla.edu; wsimon@mednet.ucla.edu; kbreger@mednet.ucla.edu) by 0800 on Monday, July 7th, 2008. The resident or intern with the most correct answers at the end of each month will receive a prize!

Case: A 49-year-old woman presented to care after burning her right thumb, which resulted in a subcutaneous ulcer. Subsequently, she developed multiple lesions on both of her legs (shown below). Histology taken from the skin biopsy is also shown.



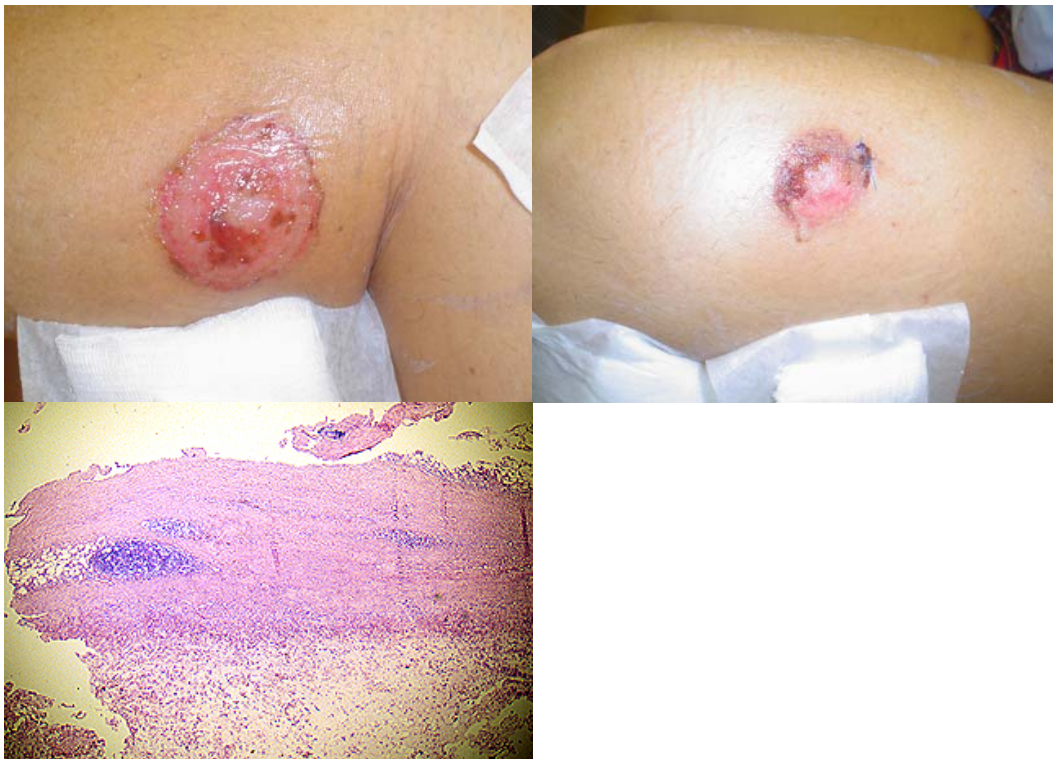

Questions:

1. What is the diagnosis?
2. What condition is this disorder commonly associated with?
3. What is the initial treatment?